



arogya spandan

the rhythm of holistic healing...

Prestigious Membership



ECP | CHELATION | OZONE | NUTRITION



Patient Case Study # 79503

Ground Floor, Aditi Apartment, Karnik Chowk, Karnik Road, Kalyan (W)
421301, Thane, Maharashtra Email: care@arogyaspandan.com,
Website: www.arogyaspandan.com



**For Appointments :
8652750555**

LIVEDOID VASCULOPATHY WITH ULCERATIONS

45 year old female patient came to us with severe pain over the right ankle .

Known case of -Hypertension

Disease history is -
spontaneous ulcers on right ankle with surrounding erythema, edema.

No history found of - DM , IHD , PVD , COPD , BA

Chief complaints - sever pain over lesions
Pain increases on movement, walking Itching and minimal burning sensation
Since 5 months.

On examination findings are -
crushed lesions with moderate tenderness

Minimal thick Yellowish secretion
Sever erythema and telangiactasis

Hyperpigmentation with edema
Over right medial and lateral malleolus

USG Doppler - dialated GSV and origin of SSV varicosities

Pathology - CBC normal , BSL normal , CRP normal

Diagnosis - LIVEDOID VASCULOPATHY WITH ULCERATIONS

Before Treatment



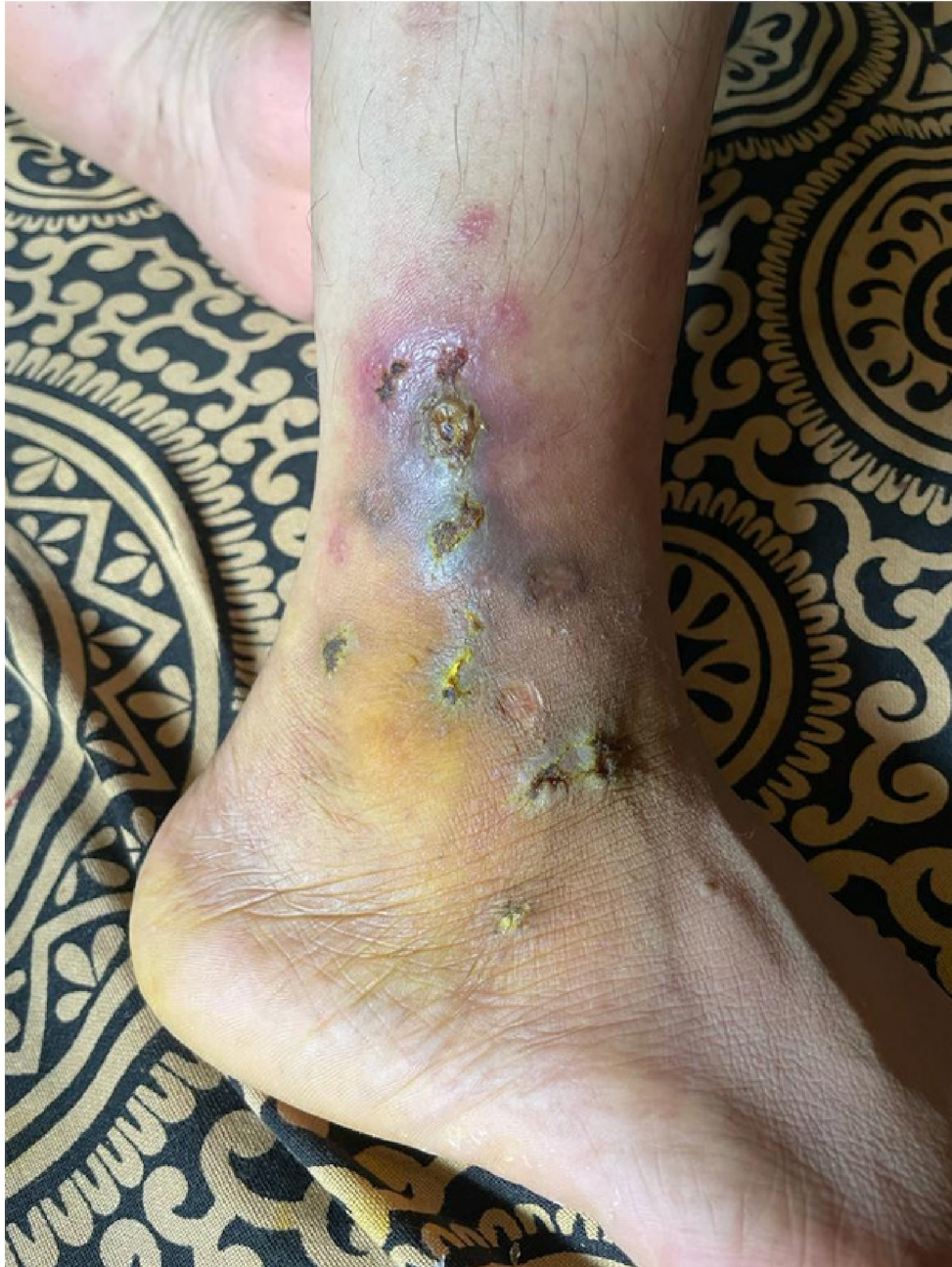

During Treatment



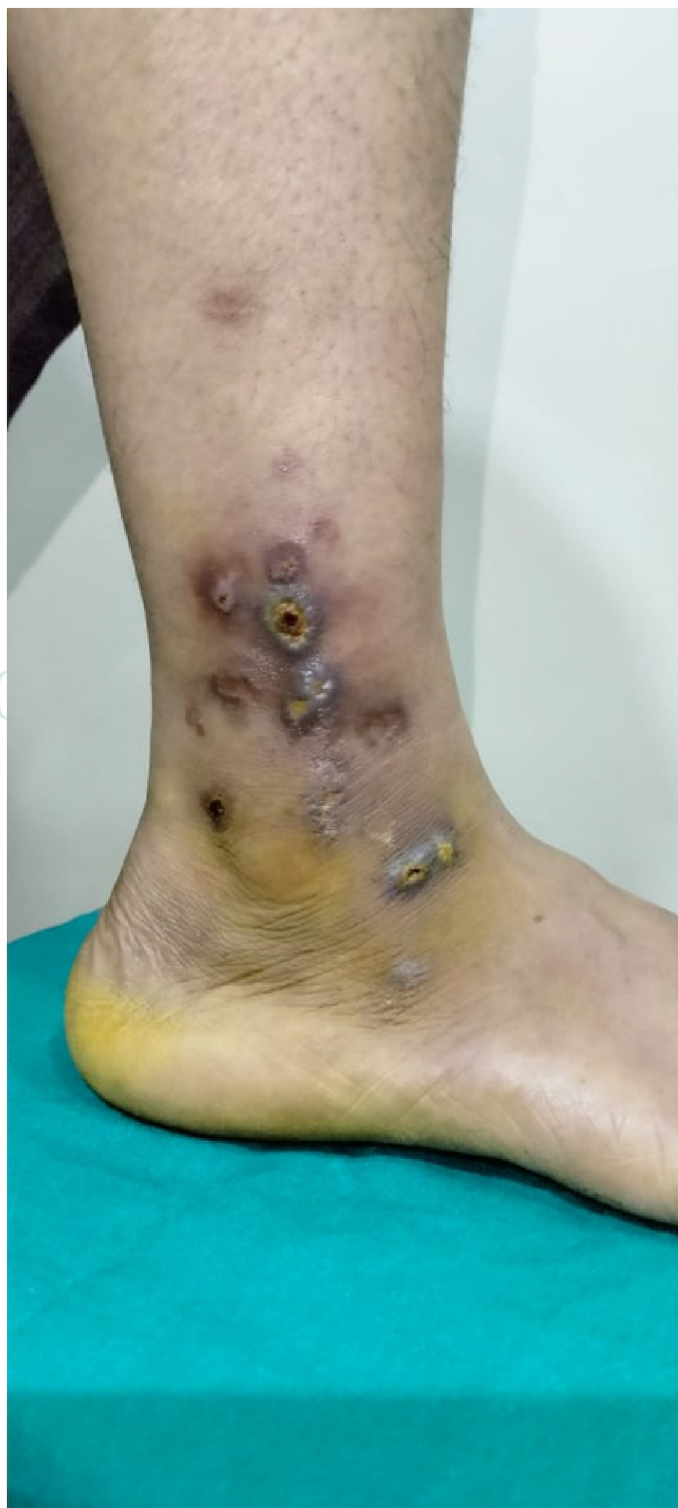

After Treatment





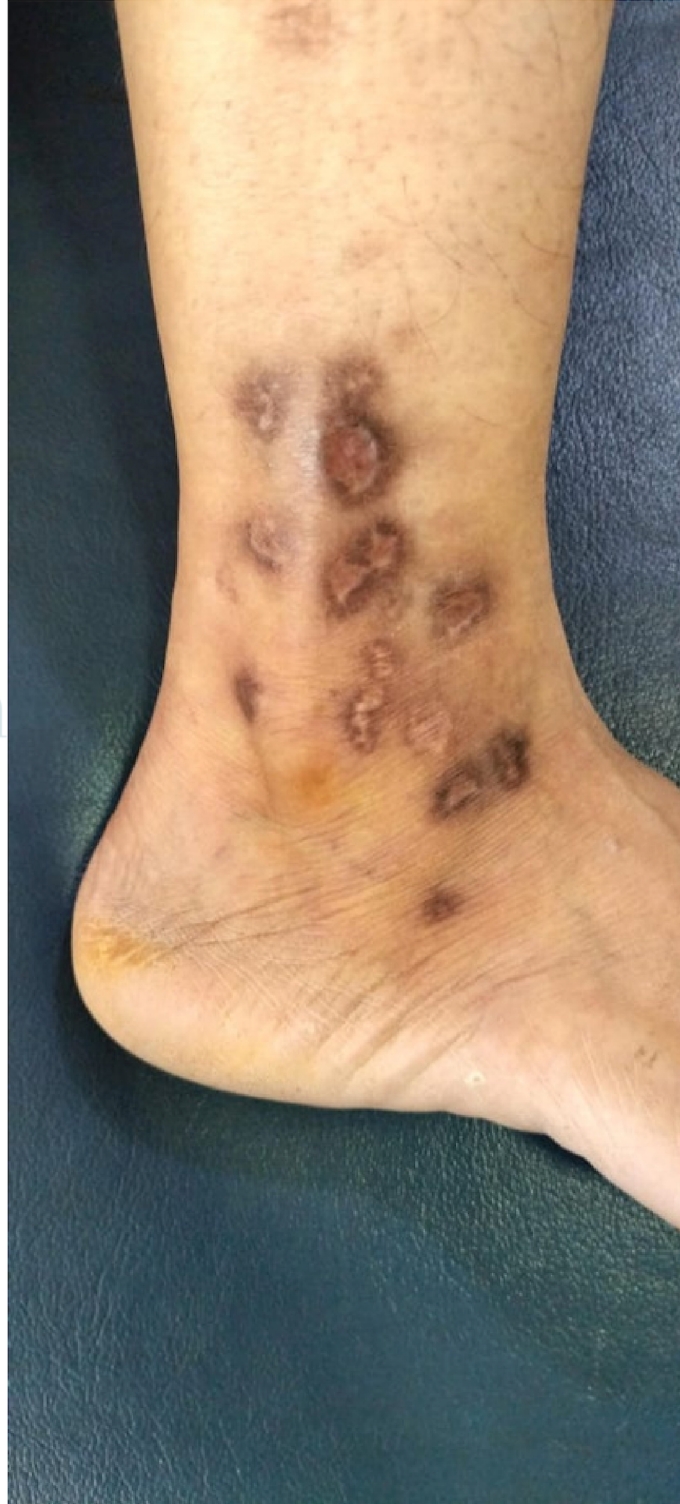

arogya spandan

the rhythm of holistic healing...

ECP | CHELATION | OZONE | NUTRITION

**Ground Floor, Aditi Apartment, Karnik Chowk, Karnik Road, Kalyan (W) 421301, Thane, Maharashtra.
Websiet: www.arogyaspandan.com, Email: care@arogyaspandan.com, Tel: 8652750555**